# Study of optimum arm position for ultrasound visualisation of the brachial plexus at the axilla

Shruti S. Patil, Kiran A. Gaikwad, Preeti S. Rustagi

Lokmanya Tilak Municipal Medical College, Sion, Mumbai, Maharashtra, India

#### **Abstract**

**Background:** Visualisation and separate blockade of the four primary constituent nerves (radial, median, ulnar, musculocutaneous) increases the success rate of ultrasound-guided brachial plexus block at the axillary level. However, the upper limb is still positioned as if performing the landmark-oriented approach described by Winnie, with the shoulder and elbow at 90°. Thus, we aimed to find the optimum arm position for visualisation of the brachial plexus at the axilla using ultrasound.

**Methods:** After the Institutional Ethics Committee's approval, this prospective observational study was conducted on 36 consenting individuals more than 18 years of age. The ultrasound probe was placed on a short axis at the intersection of the pectoralis major muscle and the biceps brachii muscle, with just enough probe pressure to cause light compression of veins. Each arm was placed in three different positions – shoulder at 90° and elbow at 90°, shoulder at 90° and elbow at 0°, and shoulder at 120° and elbow at 90° – in which the nerves were assessed using a six-point visibility scale. The path of each nerve was traced down for confirmation. Distance from the skin to axillary artery, skin to individual nerves, and artery to nerves was measured.

**Results:** Visibility scores of the individual nerves and the distances measured in the three positions were comparable (P > 0.05). The skin artery and skin nerve distances were the shortest in the 120/90 position, and the radial nerve was more often located in this position.

**Conclusions:** Arm position with 120° shoulder and 90° elbow had favourable results. Further studies will confirm its clinical utility and block success rate.

Key words: brachial plexus, axilla, visualisation, nerves.

Anaesthesiol Intensive Ther 2024; 56, 4: 246-251

Received: 03.02.2024, accepted: 06.09.2024

## **CORRESPONDING AUTHOR:**

Dr. Shruti S. Patil, Lokmanya Tilak Municipal Medical College, Sion, Mumbai, Maharashtra, India, e-mail: dr.shrutipatil@gmail.com

Since the description of the axillary approach to the brachial plexus block by Dr Halstead et al. in 1884, it has become the most performed peripheral nerve block for forearm and hand surgery, mainly due to the low incidence of complications and increased patient satisfaction [1-3]. Using ultrasound (USG) for brachial plexus block has become the standard of care. USG-guided axillary plexus block is a technically feasible, safe and effective modality that allows visualisation of the individual nerves. Better visualisation ensures minimum tissue trauma, decreased incidence of nerve damage, and the use of lower doses of local anaesthetic, hence reducing complications [4]. The median, ulnar and radial nerves are arranged around the axillary artery but may be subject to anatomical variation. The musculocutaneous nerve may be located between the biceps and coracobrachialis muscle, within the coracobrachialis muscle or near the median nerve [1, 5–8]. Identifying the individual nerves

and separate blockade of the four main constituent nerves significantly increases the success rate [3, 4]. Despite prevalent use of USG to perform peripheral nerve blocks, most anaesthesia providers still position the extremity as per landmark-oriented approaches that were generally based on anatomical studies. For example, the brachial plexus in the axillary region is approached with the extremity positioned as Winnie [9] described with the shoulder and elbow at 90° [4]. The brachial plexus at the axillary level is also susceptible to rearrangement of its structures according to the arm's position [4]. Hence, in this study, we decided to find the optimum arm position to visualise the brachial plexus at the axilla using USG. The primary objective was to study USG visibility of the brachial plexus at the axilla in three different arm positions commonly used for block performance. The secondary objective was to correlate the visibility with age, gender, body mass index (BMI), and laterality.

# **METHODS**

This prospective observational study was conducted in 36 adults of either sex above 18 years of age posted for upper limb surgery from June 2021 to December 2023 at a tertiary care hospital after institutional ethics committee approval (vide approval number ECR/266/Lokmanya/Inst/MH/ 2013RR-16-REF NO: D02021080 dated 7 May 2021). Written informed consent was obtained for participation in the study and use of the patient data for research and educational purposes. The research was conducted following the principles of the Declaration of Helsinki, 2013. Those refusing to participate, with shoulder movement restrictions, BMI greater than 35 kg m<sup>-2</sup>, local swelling, pain, and infection, were excluded from the study. USG examinations were performed by senior experienced anaesthesiologists using one USG machine (Samsung Sonoace R7) with a linear multifrequency probe of 5–12 MHz. The probe was placed perpendicular to the nerves, artery and humerus (short axis) at the intersection between the lower border of the pectoralis major muscle and the biceps brachii muscle. Probe pressure exerted on the skin was just enough to cause light compression of veins. Each arm was placed in three different positions using a goniometer:

- 1) shoulder at 90° and elbow at 90° (90/90) (conventional);
- 2) shoulder at 90° and elbow at 0° (90/0);
- 3) shoulder at 120° and elbow at 90° (120/90).

Images were captured, saved, and encrypted during each scan for subsequent viewing and assessment. In each scan radial, median, ulnar and musculocutaneous nerves were assessed for visibility using a six-point visibility scale: 0 - no nerve identified, 1 – nerve identified with a high probability, 2 - nerve identified, but most of it not visible, 3- nerve identified, more than 50% of its borders can be precisely distinguished from surrounding structures, 4 - nerve completely visible, but fascicles poorly defined, 5 - nerve completely visible and multiple fascicles identifiable [4, 10]. The USG probe was then moved slowly down from the axilla to the elbow joint, following the path of each nerve and then back to the axilla for confirmation of the nerve [5]. Thereafter, skin to the axillary artery and skin to the individual nerve (median, ulnar, radial and musculocutaneous) distances were measured

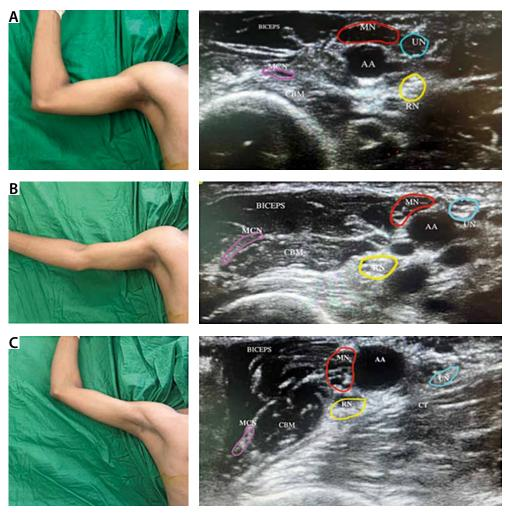

FIGURE 1. Three arm positions and respective sono-anatomy for visibility of nerves. A) Position 90/90; B) position 90/0; C) position 120/90

TABLE 1. Summary of parameters in three different arm positions

Distance (cm)	Arm position (mean $\pm$ standard deviation)			<i>P</i> -value
	90/90	90/0	120/90	ANOVA
	n = 27	n = 25	n = 29	
S-AA (n = 36)	$0.82 \pm 0.32$	$0.77 \pm 0.28$	$0.68 \pm 0.21$	0.860
S-MN ( <i>n</i> = 36)	$0.76 \pm 0.34$	0.72 ± 0.25	$0.67 \pm 0.23$	0.421
S-UN ( <i>n</i> = 36)	$0.87 \pm 0.28$	$0.87 \pm 27$	$0.78 \pm 0.26$	0.240
S-MCN (n = 36)	1.77 ± 0.50	$1.69 \pm 0.44$	$1.7 \pm 0.47$	0.771
S-RN	1.14 ± 0.30	1.13 ± 0.19	1 ± 0.29	0.105
	n = 27	n = 25	n = 29	
AA-MN ( <i>n</i> = 36)	$0.41 \pm 0.01$	$0.39 \pm 0.08$	$0.43 \pm 0.13$	0.474
AA-UN (n = 36)	$0.50 \pm 0.12$	0.49 ± 0.12	0.52 ± 0.14	0.529
AA-MCN (n = 36)	1.42 ± 0.49	1.29 ± 0.52	1.18 ± 0.53	0.172
AA-RN	$0.48 \pm 0.13$	0.71 ± 0.49	$0.70 \pm 0.36$	0.290
	n = 27	n = 25	n = 29	
Visibility score — MN	2.55 ± 0.56	2.61 ± 0.55	$2.64 \pm 0.54$	0.807
Visibility score — UN	2.33 ± 0.53	2.39 ± 0.55	2.33 ± 0.53	0.081
Visibility score — MCN	3.78 ± 0.59	$3.78 \pm 0.48$	$3.78 \pm 0.59$	1.00
Visibility score — RN	$0.94 \pm 0.83$	0.89 ± 1	$0.80 \pm 0.85$	0.805

S-AA — skin to axillary artery, S-MN — skin to median nerve, S-UN — skin to ulnar nerve, S-MCN — skin to musculocutaneous nerve, S-RN — skin to radial nerve, AA-MN — axillary artery to median nerve, AA-UN — axillary artery to ulnar nerve, AA-MCN — axillary artery to musculocutaneous nerve, AA-RN — axillary artery to radial nerve.

in centimetres (cm). Also, the distance between each nerve and an axillary artery was noted in cm (Figure 1). For subjects in whom the musculocutaneous nerve could not be seen, scanning was performed 5 cm below the previous point (point of intersection of pectoralis major muscle and biceps brachii). The need to scan downward was noted.

# **RESULTS**

A sample size of 36 patients per group was derived from previous literature, with 90% statistical power, 5% level of type I error ( $\alpha$ ) and 10% type II error ( $\beta$ ). The means were compared using the *t*-test or ANOVA test, as appropriate. All tests were three-tailed, and differences with a *P*-value  $\leq$  0.05 were deemed statistically significant. The correlation of BMI, gender and laterality with visibility score was calculated using Pearson's correlation coefficient.

The data was analysed using the IBM SPSS Statistics application, version 25.

The mean age of our study population was 33.80  $\pm$  11.91 years, with 80.6% of the population being male. The average BMI was 24.57  $\pm$  3.91 kg m<sup>-2</sup>: 52.8% of the study population had average body weight, eleven patients (30.6%) were overweight, four patients (11.1%) were obese, and 2 (5.6%) patients were underweight [3].

We studied the left hand in 22 (61.1%), whereas the right hand was studied in 14 (38.9%) of the study sample.

Skin-axillary artery (S-AA), skin-median nerve (S-MN), skin-ulnar nerve (S-UN), skin-radial nerve (S-RN) and skin-musculocutaneous nerve (S-MCN) distances were shortest in arm position 120/90 and longest in arm position 90/90. However, the difference was not significant (Table 1, Figure 2).

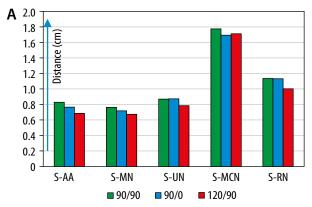

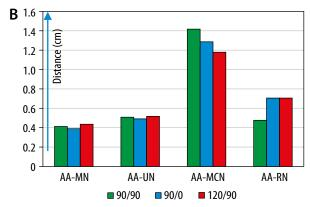

S-AA – skin to axillary artery, S-MN – skin to median nerve, S-UN – skin to ulnar nerve, S-MCN – skin to musculocutaneous nerve, S-RN – skin to radial nerve, AA-MN – axillary artery to median nerve, AA-UN – axillary artery to ulnar nerve, AA-MCN – axillary artery to musculocutaneous nerve, AA-RN – axillary artery to radial nerve.

FIGURE 2. A) Comparison of distance from skin to nerves in 3 arm positions. B) Comparison of distance from axillary artery to nerves in 3 arm positions

Axillary artery-nerve distances were comparable in all positions (Table 1, Figure 2).

It was necessary to scan downwards to visualise the musculocutaneous nerve in 2 patients in position 90/90, 1 patient in position 90/0 and 3 patients in position 120/90.

The visibility scores for individual nerves and the mean visibility scores were comparable in all three groups (Table 1, Figure 3).

The radial nerve could not be visualised in 25% of patients in the 90/90 position, 30% in the 90/0 position and 19% in the 120/90 position, but this was not statistically significant (P = 0.55).

There was a negative correlation between BMI and the mean visibility score in all three positions, but it was comparable in all three groups (Figure 4). Similarly, the correlation of laterality and gender with mean visibility scores was comparable.

## DISCUSSION

Various researchers have described the individual nerves and their morphology at the axilla on USG [1, 7, 11–13]. Individual nerves' scanning and tracing techniques for their precise localisation have also been delineated [5, 14, 15]. The frequent anatomical variations and rearrangement of the nerves in the axilla after various degrees of arm abduction emphasise the need to locate individual nerves [16–20]

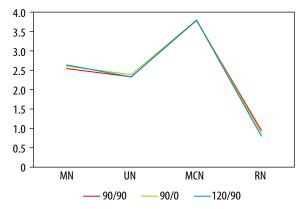

FIGURE 3. Mean visibility score of median nerve (MN), ulnar nerve (UN), musculocutaneous nerve (MCN), radial nerve (RN)

separately. Even with the advent of USG, extremities are often positioned as if performing landmark-oriented approaches with the shoulder and elbow at 90 degrees [3, 9]. However, there is a dearth of literature describing other positions. Demographic data in our study was comparable to previous studies [3, 4, 6, 8, 12]. Various authors scanned and labelled the intersection junction between the lower border of the pectoralis major muscle and the biceps brachii muscle as the proximal position (P) and a point 5 cm distal to this as position 'D'. They noted findings in both locations in all the patients [3, 4, 6]. We decided to scan the axilla in the distal location only

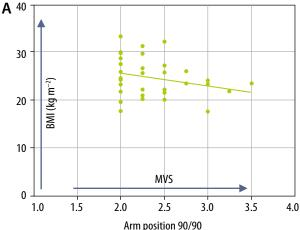

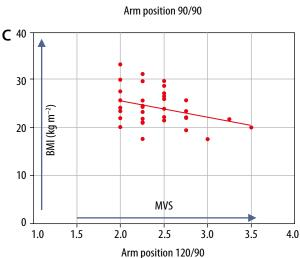

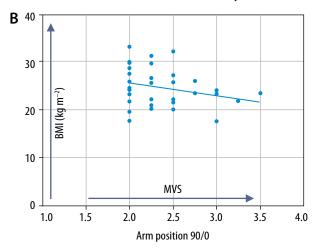

FIGURE 4. Correlation of body mass index (BMI) with mean visibility score (MVS) in all 3 positions

if the musculocutaneous nerve was not visualised in location P. In our study, it was necessary to scan downwards in 2, 1 and 3 patients in 90/90, 90/0 and 120/90 groups, respectively.

The S-AA and the skin-nerve distances were the shortest in 120/90 position and the longest in position 90/90. This was comparable to observations of previous researchers who studied the distances in the infraclavicular region [16, 17]. However, another researcher had variable results [4]. A possible explanation for this would be that stretching the muscles and tissues with increasing arm abduction causes a decrease in their cross-section thereby making the nerve more superficial and accessible [4, 8, 16, 17]. This could minimise the tissue trauma while approaching the nerve.

The artery-nerve distances were comparable in different arm positions, as in the findings of previous researchers [4]. Other researchers favoured the 160–180 shoulder position for the AA-MCN distance [8].

Ozturk *et al.* [3] measured the median nerve—musculocutaneous nerve distance, which was shortest in the 90/0/D position, and considered it safer and more effective for axillary nerve block. They did so because the musculocutaneous nerve lies outside the neurovascular bundle and is subject to frequent anatomical variations. It is also vital to block it for complete forearm anaesthesia.

Our study showed that the visibility of the nerves was similar in all three positions. In contrast, a previous researcher found significantly higher visibility scores in the shoulder 180 positions for all nerves [4, 16, 17]. However, using the 180° shoulder position is highly unlikely in routine practice as it can cause pain, discomfort and excessive stretching of tissues and nerves.

The radial nerve could be visualised more often in 120/90, but this was not statistically significant. However, Wong et al. [12] (90/0 position) could locate the radial nerve in 95% of their scans, with poor visibility in 30%. Their success in finding the radial nerve was attributed to combined use of USG and nerve stimulation, allowing more precise localisation. The difficulty in imaging the radial nerve may be because of its depth and tendency to lie in the shadow of other structures, such as the axillary artery, the axillary veins and the ulnar nerve, compared with the more superficial nerves. The angle of the radial nerve path relative to the skin surface may exacerbate the difficulty.

The musculocutaneous nerve had the best overall visibility in all three positions (3.77  $\pm$  0.50). We could identify the musculocutaneous nerve in all patients compared to some previous researchers [3].

Our study found a negative correlation between BMI and mean visibility, whereas some researchers found no correlation between the two [3].

In conclusion, the nerve artery distances and visibility were comparable in all three arm positions. So, our primary objective was not reached. The skinartery and the skin-nerve distances were shortest in the 120/90 positions; also, the radial nerve could more often be seen in this position. Though these results were not statistically significant, they could be clinically important.

The limitation of our study was that we did not examine the efficacy of the block performed. Further studies will be needed to compare the efficacy of the block in these three arm positions.

### CONCLUSIONS

Though our findings were not consistent with previous researchers, arm position 120 shoulder and 90 elbow showed favourable results. Further studies are required to confirm its clinical utility and block success rate.

## **ACKNOWLEDGEMENTS**

- 1. Assistance with the article: none.
- 2. Financial support and sponsorship: none.
- 3. Conflicts of interest: none.
- 4. Presentation: Preliminary data for this study were presented as a poster presentation at ESRA 2022 Congress Thessaloniki, Greece 22-25 June.

### REFERENCES

- Lopera-Velásquez M, Restrepo-Garcés C. Ultrasound and nerve stimulation-guided axillary block. Rev Colomb Anestesiol 2016; 44: 30-35. DOI: 10.1016/i.rcae.2015.11.004.
- 2. Satapathy A, Coventry D. Axillary brachial plexus block. Anesthesiol Res Pract 2011; 173796: 1-5. DOI: 10.1155/2011/173796.
- Ozturk O, Tezcan A, Bilge A, Erdem E, Yagmurdur H, Dost B. Importance of the upper extremity position for a safe and effective Axillary block: a comparative study. Turk J Anaesthesiol Reanim 2017; 45: 164-168. DOI: 10.5152/TJAR.2017.33349.
- 4. Frkovic V, Ward C, Preckel B, Lirk P, Hollmann MW, Stevens MF, et al. Influence of arm position on ultrasound visibility of the axillary brachial plexus. Eur J Anaesthesiol 2015; 32: 771-780. DOI: 10.1097/EJA.0000000000000293.
- Retzl G, Kapral S, Greher M, Mauritz W. Ultrasonographic findings of the axillary part of the brachial plexus. Anesth Analg 2001; 92: 1271-1275. DOI: 10.1097/00000539-200105000-00037.
- Christophe JL, Berthier F, Boillot A, Tatu L, Viennet A, Boichut N, et al. Assessment of topographic brachial plexus nerves variations at the axilla using ultrasonography. Br J Anaesth 2009; 103: 606-612. DOI: 10.1093/bja/aep207.
- Spence B, Sites B, Beach M. Ultrasound-guided musculocutaneous nerve block: a description of a novel technique. Reg Anesth Pain Med 2005; 30: 198-201. DOI: 10.1016/j.rapm.2004.09.009.
- Bloc S, Mercadal L, Garnier T, Huynh D, Komly B, Leclerc P, et al. Shoulder position influences the location of the musculocutaneous nerve in the axillary fossa. J Clin Anesth 2016; 33: 250-253. DOI: 10.1016/j.jclinane.2016.03.006.
- Winnie A, Collins V. The subclavian perivascular technique of brachial plexus anesthesia. Anesthesiology 1964; 25: 353-363. DOI: 10.1097/00000542-196405000-00014.
- Bruhn J, Van Geffen G, Gielen M, Scheffer G. Visualization of the course of the sciatic nerve in adult volunteers by ultrasonography. Acta Anaesthesiol Scand 2008; 52: 1298-1302. DOI: 10.1111/ j.1399-6576.2008.01695.x.
- Bargalló X, Carrera A, Sala-Blanch X, Santamaría G, Morro R, Llusá M, et al. Ultrasound-anatomic correlation of the peripheral nerves of the upper limb. Surg Radiol Anat 2010; 32: 305-314. DOI: 10.1007/s00276-009-0583-y.

- Wong D, Thomas R, Barrington M. Sonographic location of the radial nerve confirmed by nerve stimulation during Axillary brachial plexus blockade. Reg Anesth Pain Med 2009; 34: 503-507. DOI: 10.1097/ AAP.0b013e3181ae7323.
- Ustuner E, Yilmaz A, Özgencil E, Okten F, Turhan S. Ultrasound anatomy of the brachial plexus nerves in the neurovascular bundle at the axilla in patients undergoing upper-extremity block anesthesia. Skeletal Radiol 2013; 42: 707-713. DOI: 10.1007/s00256-013-1578-7.
- 14. Matsuda H, Oka Y, Takatsu S, Katsube R, Yoshida R, Oyama T, et al. Ultrasound-guided block of selective branches of the brachial plexus for vascular access surgery in the forearm: a preliminary report. J Vasc Access 2016; 17: 284-290. DOI: 10.5301/jva.5000513.
- Sehmbi H, Madjdpour C, Shah U, Chin K. Ultrasound guided distal peripheral nerve block of the upper limb: a technical review. J Anaesthesiol Clin Pharmacol 2015; 31: 296-307. DOI: 10.4103/0970-9185.161654.
- Ruíz A, Sala X, Bargalló X, Hurtado P, Arguis M, Carrera A. The influence of arm abduction on the anatomic relations of infraclavicular brachial plexus: an ultrasound study. Anesth Analg 2009; 108: 364-366. DOI: 10.1213/ane.0b013e31818c94da.
- Bigeleisen P, Wilson M. A comparison of two techniques for ultrasound guided infraclavicular block. Br J Anaesth 2006; 96: 502-507. DOI: 10.1093/bja/ael024.
- Beheiry E. Anatomical variations of the median nerve distribution and communication in the arm. Folia Morphol 2004; 63: 313-318.
- Remerand F, Laulan J, Couvret C, Palud M, Baud A, Velut S, et al. Is the musculocutaneous nerve really in the coracobrachialis muscle when performing an axillary block? An ultrasound study. Anesth Analg 2010; 110: 1729-1734. DOI: 10.1213/ANE.0b013e3181dc25c8.
- Loukas M, Aqueelah H. Musculocutaneous and median nerve connections within, proximal and distal to the coracobrachialis muscle. Folia Morphol 2005; 64: 101-108.